

2023-01-04 06:40:04

Data for reference only:

<< Conclusions >>

Name : noun morn

Sex : Female Age : 73

Section: 18

RoomID: _____

BedID: _____

ID: _____

Operator: hh

Custom1: _____

Custom2: _____

Custom3: _____

HR [bpm] : 76

PR Interval [ms] : 320

P Duration [ms] : 120

QRS Duration [ms] : 85

T Duration [ms] : 260

QT/QTc [ms] : 395/444

P/QRS/T Axis [deg] : -85.2/15.0/-7.5

R(V5)/S(V1) [mV] : 1.65/0.81

R(V5)+S(V1) [mV] : 2.46

Longitudinal Left axis deviation;
I AV block;
II III aVF V4 V5 Abnormal T wave;

****Report need physician confirm****

Physician: _____

AUTO 10mm/mV

10mm/mV

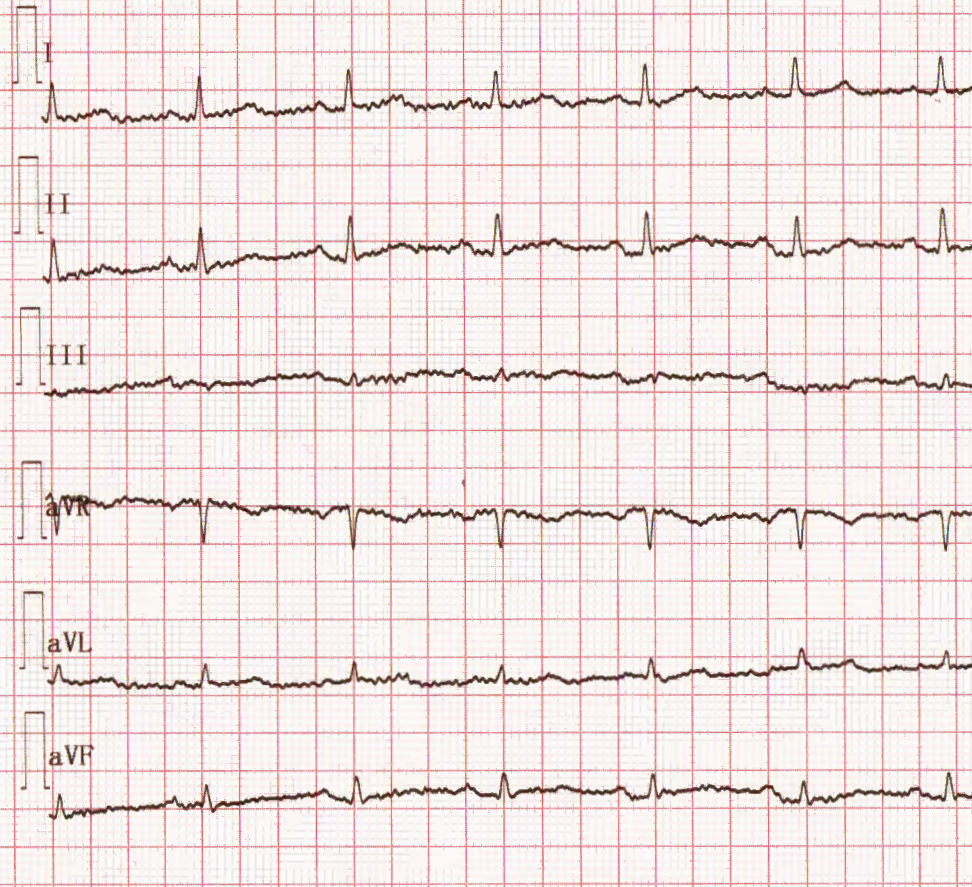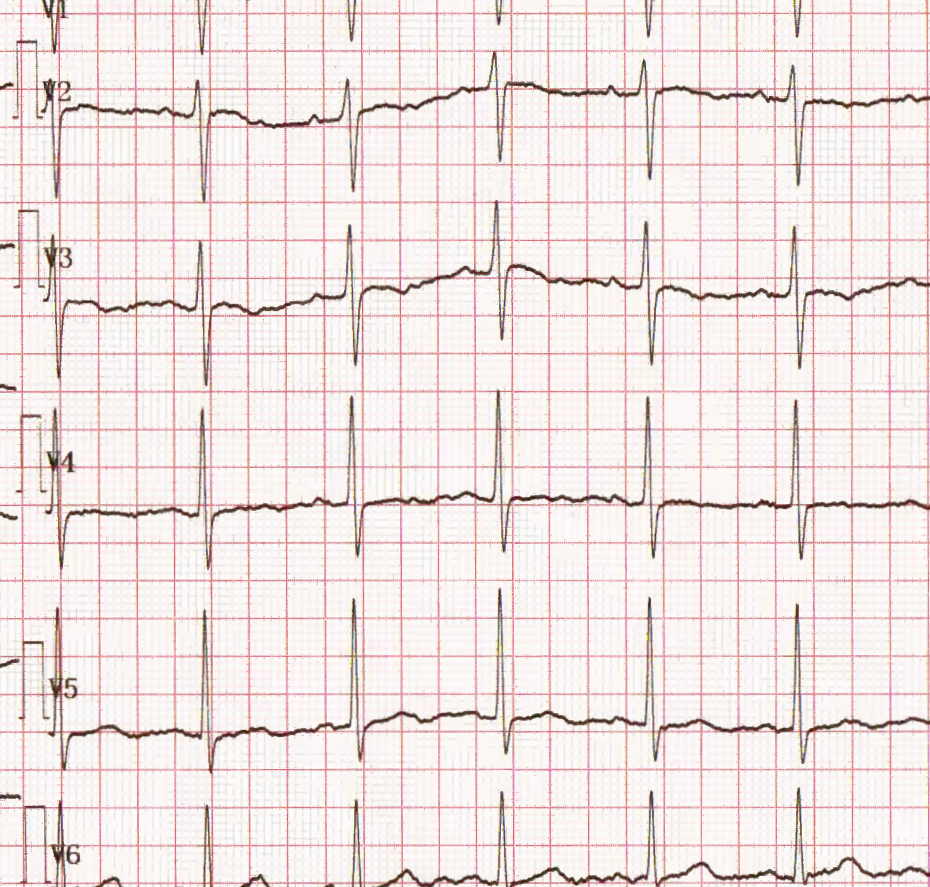

II 10mm/mV

25mm/s EMG25Hz